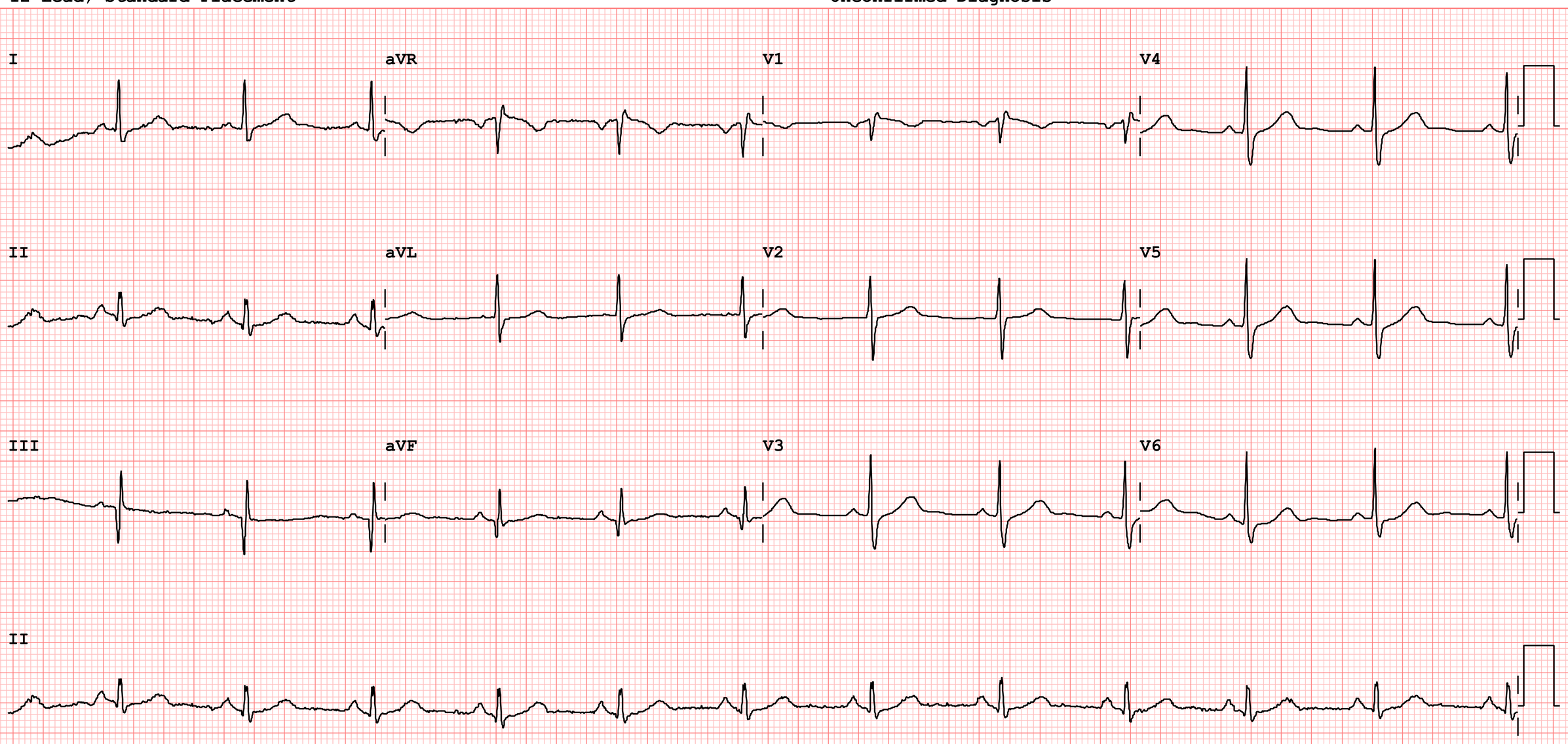
KOYYADA NAGARAJU 15/02/2024 10:46:29

53 Years Male SRINIVASA HEART CENTRE,HNK,WGL.

Rate	72	. SINUS RHYTHM	normal P axis, V-rate 50- 99
RR	833	. LEFT ATRIAL ENLARGEMENT	P, P'>60mS, <-0.15mV V1
PR	135		
QRSD	91		
QT	391		
QTcB	428		
QTcF	416		
--AXIS--			
P	51		
QRS	14		
T	26		

- ABNORMAL ECG -

12 Lead; Standard Placement Unconfirmed Diagnosis



Device: Speed: 25 mm/sec Limb: 10 mm/mV Chest: 10.0 mm/mV F 60~ 0.15-150 Hz 100B CL P?